

Jt Dis Relat Surg 2021;32(1):245-248

CASE REPORT

Papillary intralymphatic angioendothelioma: An extremely rare tumor

Güven Ozan Kaplan, MD¹^(b), Fethiye Damla Menku Özdemir, MD¹^(b), Diclehan Orhan, MD²^(c), Ali Emre Aksu, MD¹^(b), Figen Özgür, MD¹^(b)

¹Department of Plastic, Reconstructive and Aesthetic Surgery, Hacettepe University Faculty of Medicine, Ankara, Turkey ²Department of Pathology, Hacettepe University Faculty of Medicine, Ankara, Turkey

Papillary intralymphatic angioendothelioma (PILA) or Dabska tumor was first described by Maria Dabska in 1969. It was presented as a malignant childhood tumor that occurred in six children.^[1] In Maria Dabska's case series including six patients, two regional lymph node metastasis and one pulmonary metastasis were reported.^[1] Papillary intralymphatic angioendothelioma is generally observed in the dermis and soft tissues; however, few cases were described in deeper locations such as spleen, tongue, and testis.^[1-7] Papillary intralymphatic angioendothelioma was also reported as a primary bone tumor in some cases.^[5,6,8] Papillary intralymphatic angioendothelioma is an extremely rare tumor. To the best of our knowledge, less than 40 PILA cases have been reported in the literature.^[8] Therefore, the treatment approach remains unclear. In this article, we reported a new PILA case and our treatment strategy regarding this extremely rare tumor.

Received: July 17, 2020 Accepted: September 21, 2020 Published online: January 06, 2021

Correspondence: Fethiye Damla Menku Özdemir, MD. Hacettepe Üniversitesi Tıp Fakültesi Plastik Rekonstrüktif ve Estetik Cerrahi Anabilim Dalı, 06100 Sıhhiye, Ankara, Türkiye.

E-mail: damlamenku@gmail.com

Doi: 10.5606/ehc.2021.78112

Citation: Kaplan GO, Menku Özdemir FD, Orhan D, Aksu AE, Özgür F. Papillary intralymphatic angioendothelioma: An extremely rare tumor. Jt Dis Relat Surg 2021;32(1):245-248.

©2021 All right reserved by the Turkish Joint Diseases Foundation

This is an open access article under the terms of the Creative Commons Attribution-NonCommercial License, which permits use, distribution and reproduction in any medium, provided the original work is properly cited and is not used for commercial purposes (http://creativecommons.org/licenses/by-nc/4.0/).

ABSTRACT

Papillary intralymphatic angioendothelioma (PILA), an intralymphatic lesion of vascular ducts, is an extremely rare tumor. It is generally encountered as an unexpected pathology following excision of a vascular skin lesion. Re-excision is the commonly preferred treatment option once the pathological diagnosis is established. In this article, we present a 12-year-old male patient with a PILA treated with re-excision, skin grafting, and sentinel lymph node biopsy. The patient was symptom-free at annual follow-up. A sentinel lymph node biopsy during re-excision might be a good option in the surgical management of PILA. Frequent examination of lymph nodes and skin lesion also might be beneficial during the follow-ups.

Keywords: Dabska tumor, pathology, skin tumor, soft tissue neoplasm.

CASE REPORT

A 12-year-old male patient was admitted to our institution with the complaint of a subcutaneous nodule at his anterolateral surface of right leg. The tumor had first been noticed by the patient's family about a month ago and had grown slowly since then. Physical examination revealed a tumor, about 2 cm in diameter with a well-demarcated border. located within the skin and subcutaneous tissue on the anterolateral surface of the right leg (Figure 1). It had a bluish discoloration without pain or ulceration. The tumor was initially considered a vascular lesion and we decided to perform an excisional biopsy under local anesthesia within a week after the initial admission. The lesion was excised with 1 to 2 cm borders including skin and subcutaneous tissue above the fascial plane. A written informed consent was obtained from the patient's legal guardians.

In the pathological examination, the size of the tumor was measured $1.6 \times 1.5 \times 0.5$ cm. Histologically, the tumor was representing an intralymphatic lesion

Jt Dis Relat Surg

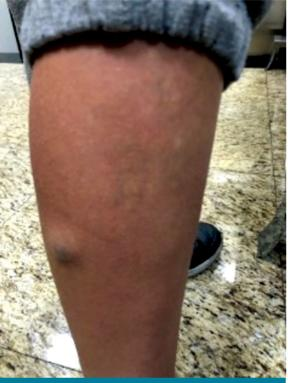

FIGURE 1. Appearance of lesion in preoperative physical examination.

composed of vascular channels and papillae with hyalinized cores (Figure 2a). Vascular channels and papillae were lined with cluster of differantiation (CD)34-positive endothelial cells (Hobnail cells) that were projecting into the lumen (Figure 2b). Surgical margins were free of tumor. Since the lymph node metastasis of the tumor was previously described in the literature, a lymph node examination was performed as soon as the pathological diagnosis was established.^[1] Lymphadenopathy was not palpated in the groin and popliteal region. There was no pathology in the ultrasound imaging of lymph nodes.

Because of the local aggressive feature of PILA, re-excision was planned.^[1] The re-excision was performed with 2 cm borders containing the fascial plane. Additionally, sentinel lymph node biopsy was performed.^[9] Pathological results of re-excision material were found free of tumor at all borders and sentinel lymph node sample material was reported as a reactive lymph node. No complications such as infection, graft loss or dehiscence were observed during the postoperative period. The patient was consulted to oncology after the second surgery.

During the physical examination at third- and sixth-month follow-up, there was no new skin lesion or palpable lymph nodes. The patient was symptomfree at the annual follow-up (Figure 3).

DISCUSSION

In 1969, Maria Dabska described papillary intralymphatic angioendothelioma as a malignant childhood tumor in six children.^[1] The tumor was described as a low-grade angiosarcoma characterized by papillary endovascular proliferations of atypical endothelial cells and anastomosing vascular channels.^[9] In 1998, Fanburg-Smith et al.^[10] renamed the tumor as PILA because of its proliferative borderline features and the lymphatic phenotype. In 2013, the latest edition of World Health Organization tumor classification (4th edition) revised the tumor description to rarely metastasizing lymphatic vascular

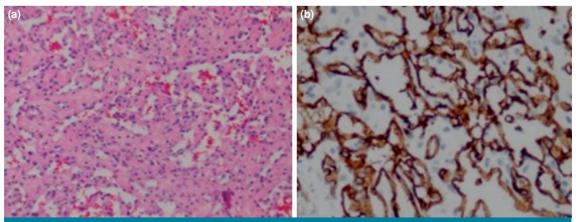

FIGURE 2. (a) Section showing an intralymphatic lesion composed of vascular channels and papillae with hyalinized cores (hematoxylin and eosin, ×120). **(b)** Immunohistochemical staining demonstrated that vascular channels and papillae were lined with CD34-positive endothelial cells (Hobnail cells). CD: Cluster of differentiation.

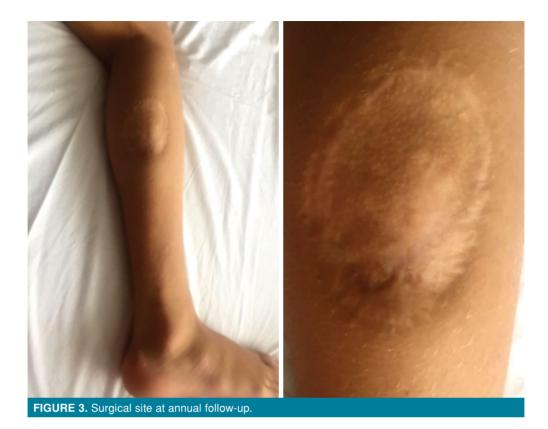

neoplasm.^[11] The PILA is an extremely rare tumor and less than 40 PILA cases have been reported in the literature.^[8] Although PILA was described as a childhood tumor, later studies revealed that both children and adults can be affected without sex predilection.^[7] Clinically, the tumor has been reported being a slow-growing intradermal nodule which was violaceous, pink, or bluish-black in color, and the diameter of the lesion varied between 1 and 40 cm.^[1,10] The diameter of the lesion was 2 cm in the patient. Thus, we preferred to perform an excisional biopsy. If the lesion is believed to require further reconstructive procedure due to the wider diameter, an incisional biopsy could be an initial option.

Most of the PILA cases are located in the dermis and soft tissues of the extremities. However, PILA may also involve deeper structures such as spleen, tongue, and testis which are originated from endothelial cells.^[1-7] Papillary intralymphatic angioendothelioma was also seen as a primary bone tumor in some cases. Papillary intralymphatic angioendothelioma was shown in epiphysis and metaphysis of distal femur, clavicle and facial bones. Papillary intralymphatic angioendothelioma of facial bones and clavicle were detected as multiple lesions.^[8] Radiographic features of PILA include periosteal reaction and radiolucency around the bone. On computed tomography scans, it has osteolytic characteristics. Besides, on magnetic resonance imaging scans, PILA has high intensity on T2-weighted images and low intensity on T1-weighted images.^[8]

Regional lymph node metastasis was observed in two of the six patients presented by Dabska in 1969 and the invasion of tumor into deeper structures including bone, musculature, fascia, and/or tendons was observed in three of the original six cases.^[1] In addition, mortality was reported in the literature due to PILA.^[1] The malignant transformation, lung, and liver metastases of PILA were shown in a recent study. The patient, who had lung and liver metastases, died three years after being diagnosed with PILA.^[12]

Clinically, PILA could resemble a cyst or other benign intradermal lesions. Only one study in the literature has shown a photograph of the primary PILA lesion.^[9,13] To the best of our knowledge, our study demonstrated the second published photo of the PILA in the literature.^[14,15]

Papillary intralymphatic angioendothelioma can be locally aggressive so that wide surgical excision seems to be the first treatment option for many authors. However, complete remission of the tumor was reported by chemotherapeutic agents.^[16] Fanburg-Smith et al.^[10] reported no recurrences, metastases, or residual tumor during follow-ups. On the other hand, regional lymph node and distal organ metastasis of PILA have been reported.^[1,12] Thus, we performed a sentinel lymph node biopsy and there was no lymph node metastasis. We believe that sentinel lymph node biopsy for PILA would be beneficial for the patients' clinical course. Also, there is no standard follow-up protocol after surgical treatment. We recommend close follow-ups by assessing local recurrence and lymph node examination. Because of the rarity of the tumor, there is no consensus about the treatment and follow-up protocols.

In conclusion, the diagnosis and treatment approach of PILA remains unclear because of the low number of reported cases. Although the prognosis of PILA seems to be favorable with wide surgical excision, the metastatic potential of the tumor should be kept in mind. As the number of published PILA cases increases, a more standard approach can be determined in diagnosis, treatment approach, and follow-up protocols of the PILA.

Declaration of conflicting interests

The authors declared no conflicts of interest with respect to the authorship and/or publication of this article.

Funding

The authors received no financial support for the research and/or authorship of this article.

REFERENCES

- 1. Schwartz RA, Dabski C, Dabska M. The Dabska tumor: a thirty-year retrospect. Dermatology 2000;201:1-5.
- Katz JA, Mahoney DH, Shukla LW, Smith CW, Gresik MV, Hawkins HK. Endovascular papillary angioendothelioma in the spleen. Pediatr Pathol 1988;8:185-93.
- Takaoka K, Sakurai K, Noguchi K, Hashitani S, Urade M. Endovascular papillary angioendothelioma (Dabska tumor) of the tongue: report of a case. J Oral Pathol Med 2003;32:492-5.
- 4. Schultheis AM, Sandmann M, Steurer S. Strong ERG

positivity in papillary intralymphatic angioendothelioma of the testis of a 24-year-old male: A case report. Case Rep Pathol 2013;2013:531479.

- McCarthy EF, Lietman S, Argani P, Frassica FJ. Endovascular papillary angioendothelioma (Dabska tumor) of bone. Skeletal Radiol 1999;28:100-3.
- Nakayama T, Nishino M, Takasu K, Hayakawa K, Toguchida J, Tanaka C. Endovascular papillary angioendothelioma (Dabska tumor) of bone. Orthopedics 2004;27:327-8.
- 7. Li B, Li Y, Tian XY, Li Z. Unusual multifocal intraosseous papillary intralymphatic angioendothelioma (Dabska tumor) of facial bones: a case report and review of literature. Diagn Pathol 2013;8:160.
- 8. Gambarotti M, Righi A, Sbaraglia M, Bianchi G, Picci P, Vanel D, et al. Intraosseous papillary intralymphatic angioendothelioma (PILA): one new case and review of the literature. Clin Sarcoma Res 2018;8:1.
- Neves RI, Stevenson J, Hancey MJ, Vangelisti G, Miraliakbari R, Mackay D, et al. Endovascular papillary angioendothelioma (Dabska tumor): underrecognized malignant tumor in childhood. J Pediatr Surg 2011;46:e25-8.
- Fanburg-Smith JC, Michal M, Partanen TA, Alitalo K, Miettinen M. Papillary intralymphatic angioendothelioma (PILA): a report of twelve cases of a distinctive vascular tumor with phenotypic features of lymphatic vessels. Am J Surg Pathol 1999;23:1004-10.
- Fanburg-Smith JC. Papillary intralymphatic angioendothelioma. In: Fletcher CDM, Bridge JA, Hogendoorn PCW, Mertens F, editors. World Health Organization classification of tumors of soft tissue and bone. Lyon: IARC Press; 2013. p. 148-9.
- Antosz Z, Zaniewski M, Kostecki J, Poreba R. Angiosarcoma arising within a malignant endovascular papillary angioendothelioma (Dabska tumor). Neuro Endocrinol Lett 2010;31:454-6.
- Silva TS, Araujo LR, Paiva GR, Andrade RG. Papillary intralymphatic angioendothelioma: Dabska tumor. An Bras Dermatol 2020;95:214-6.
- 14. Atik OŞ. Is there something new and interesting in my article? Eklem Hastalik Cerrahisi 2019;30:69.
- 15. Atik OŞ. What are the expectations of an editor from a scientific article? Jt Dis Relat Surg 2020;31:597-8.
- 16. Fiorillo A, DeRosa G, Giugliano F, DeLillo ML, Sabbatino MS, Veneziano A. Efficacy of pegylated lyposomal anthracyclines and of intra-arterial carboplatin and doxorubicin combined with local hyperthermia in a case of malignant endovascular papillary angioendothelioma. Curr Drug Deliv 2009;6:58-61.